12 Anatomical Regions for CT Radiology



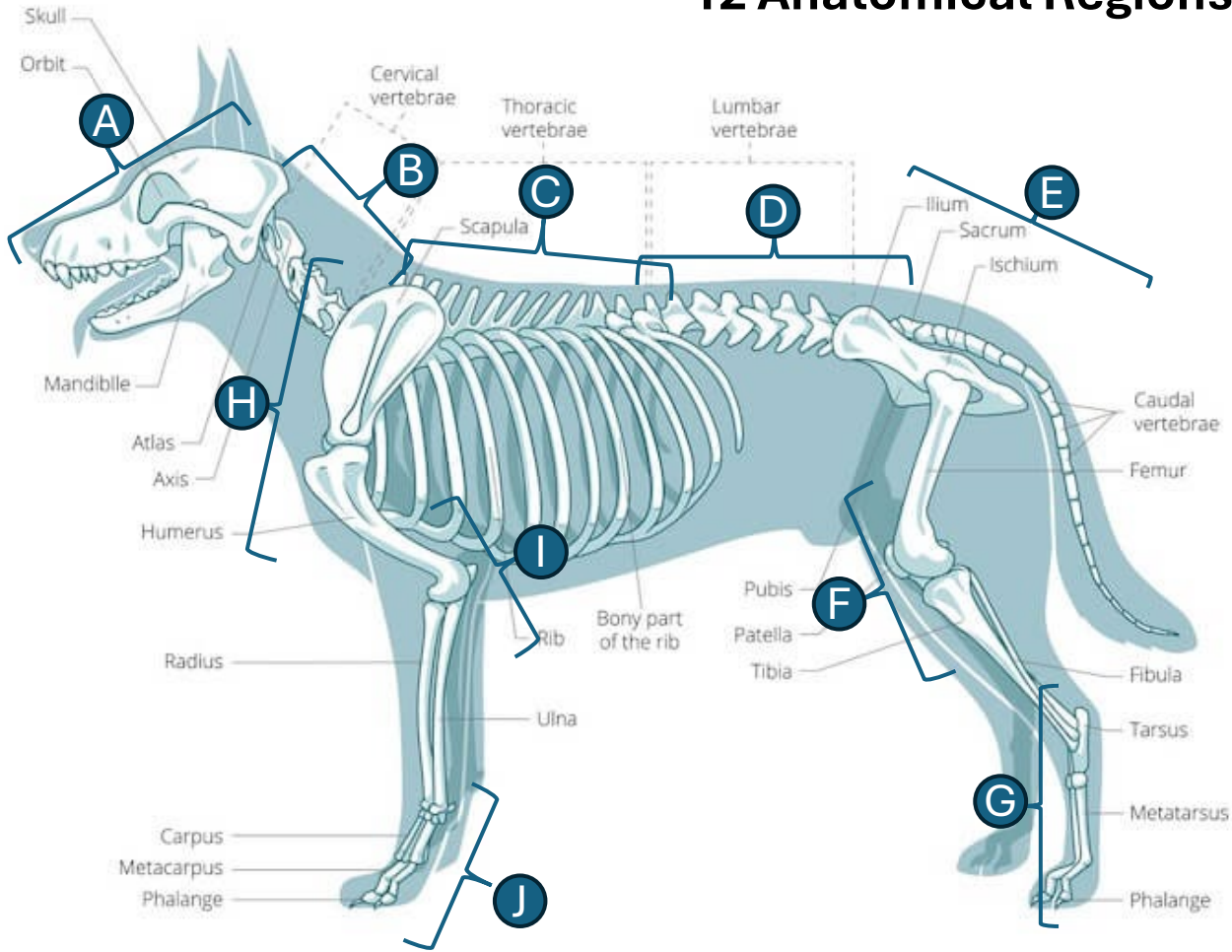

- A – **Head:** From tip of nose to mid C3
- B – **Cervical:** From back of ears to T3
- C – **Thoracic Lumbar Spine:** From T1 to L3
- D – **Lumbar Sacral Spine:** From L2 to S3
- E – **Pelvis:** From L6 to Anus
- F – **Stifle:** From Midpoint of Femur to Midpoint of Tibia / Fibula
- G – **Tarsus:** From Mid Tib / Fib to end of Phalanges



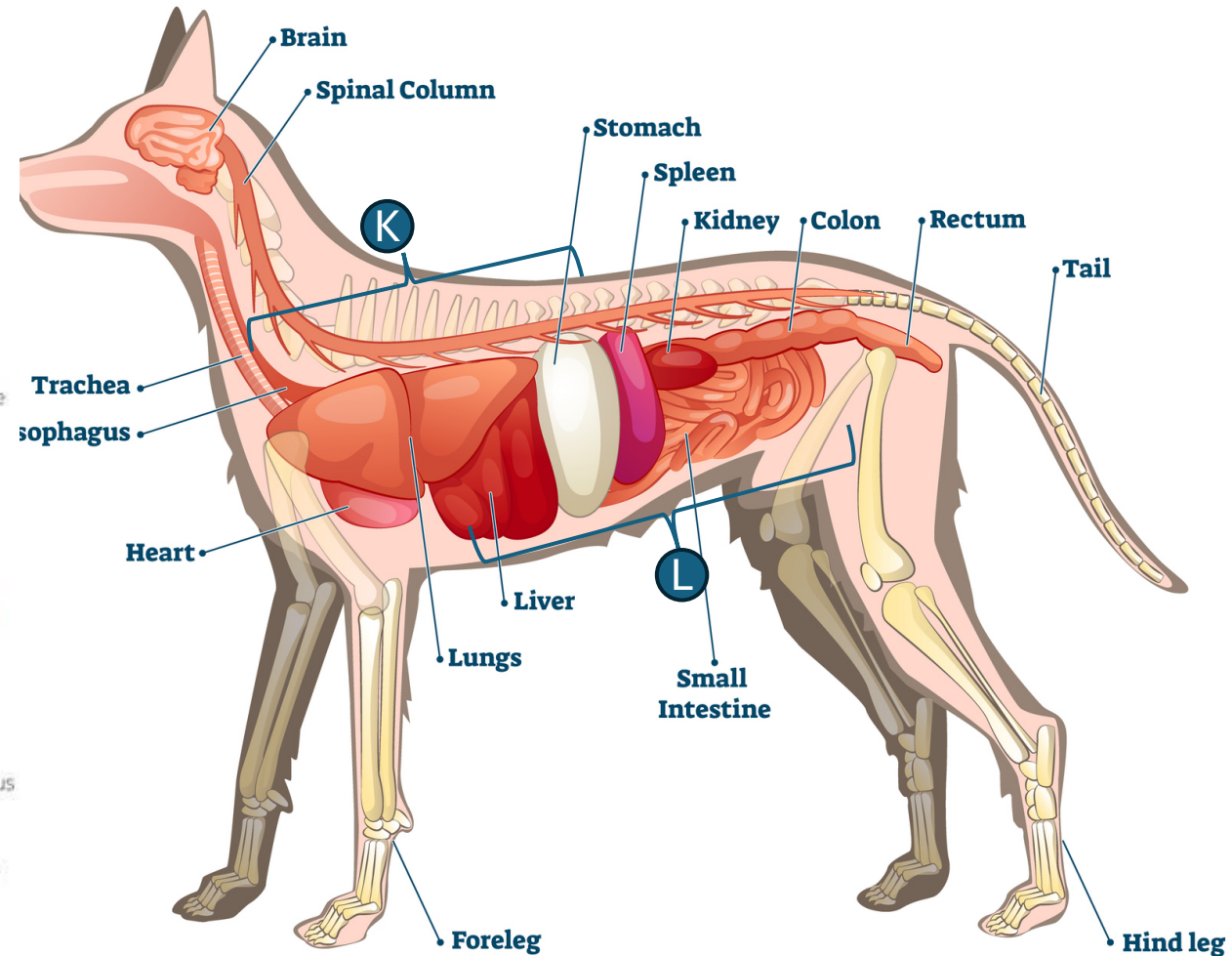

- H – **Shoulder:** From Scapula to mid Humerus
- I – **Elbows:** From Center of Elbow; 60 mm in both directions
- J – **Carpus:** From Mid Radius/Ulna to tip of Phalanges
- K – **Thorax:** From Thoracic Inlet / top of heart to end of lung lobes / diaphragm
 - Heart and Lungs
- L – **Abdomen:** From Middle of Heart to end of Bladder
 - Liver, Spleen, Stomach, Kidney, Pancreas, Intestines, Bladder